A Sonographic walk-through:

Infantile Hypertrophic Pyloric Stenosis

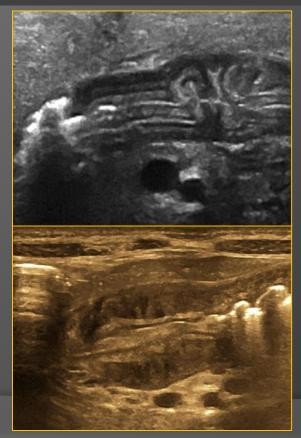

Tara K. Cielma, RDMS, RDCS, RVT, RT(S) Anjum N. Bandarkar, MD, Adebunmi O. Adeyiga, MD,

Diagnostic Imaging and Radiology, Children's National Health System, Washington, D.C.,

Objectives

 Review sonographic anatomy of normal and abnormal pylorus

Illustrate technical approach to pyloric ultrasound

Oescribe tips & tricks to minimize equivocal exams

Introduction

- Infantile hypertrophic pyloric stenosis (IHPS) is a common condition affecting young infants, in which the antropyloric portion of the stomach becomes abnormally thickened and manifests as obstruction to gastric emptying.
- Not present at birth, but mechanical obstruction typically develops in the first 2-12 weeks of life.
- Most common condition requiring surgery in infants.
- Treatment: Surgical pyloromyotomy.

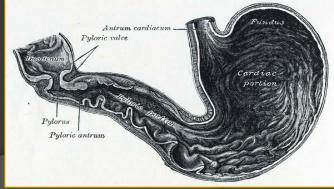

Drawing of pylorus specimen

Background

M>F

4:1

3 in 1000 incidence

Familial Disposition, Unknown etiology

Clinical Presentation

- The infant presents with a recent onset of forceful nonbilious vomiting, typically described as "projectile."
- Initially intermittent, the frequency of emesis increases with time. Vomitus may be stained with blood due to rupture of small capillaries in gastric mucosa.
- Dehydration and weight loss are often present. Occasionally, indirect hyperbilirubinemia may be seen.
- Hypochloremic metabolic alkalosis is the characteristic biochemical abnormality because vomiting of gastric contents leads to depletion of sodium, potassium and hydrochloric acid.

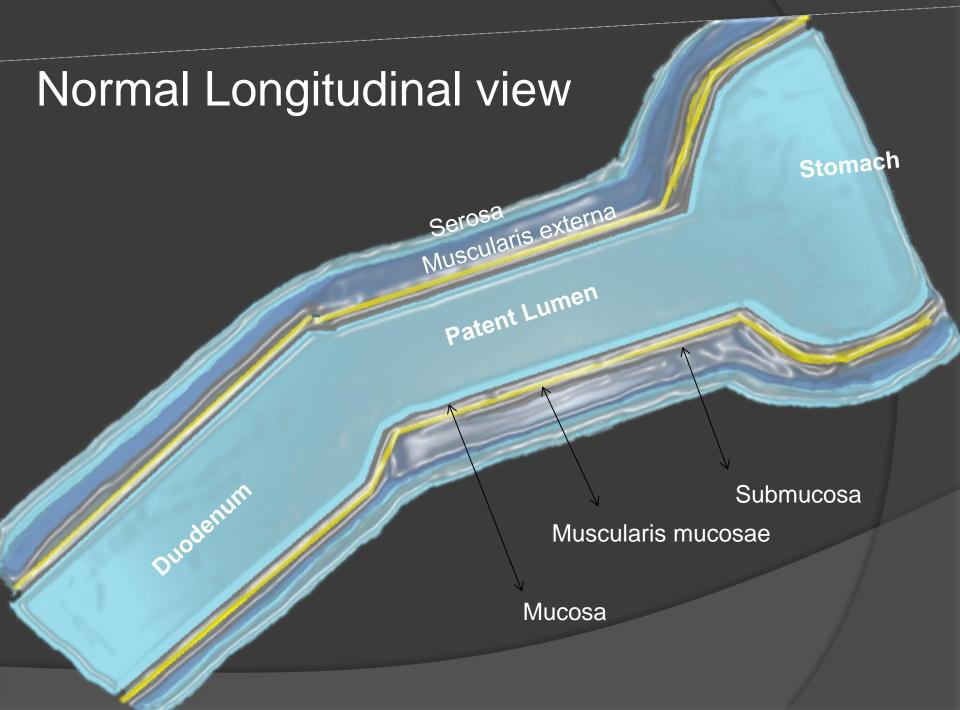

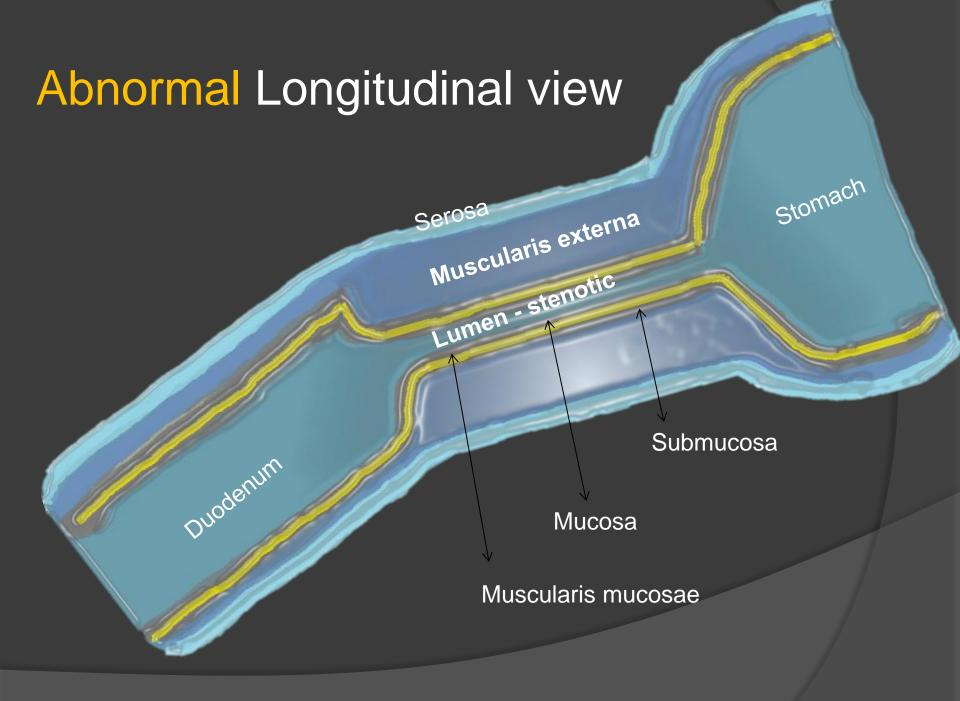

Abnormal Transverse view

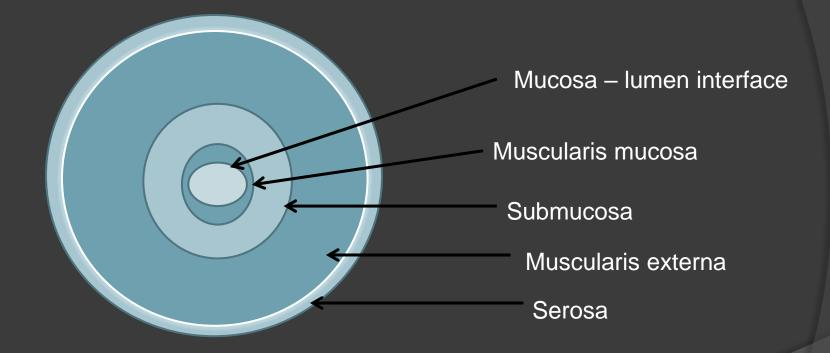

Layers from innermost to outermost

Mucosa- echogenic Muscularis mucosa- hypoechoic

Submucosa- echogenic

Muscularis externa- hypoechoic

Serosa- echogenic

Normal Pylorus Transverse image

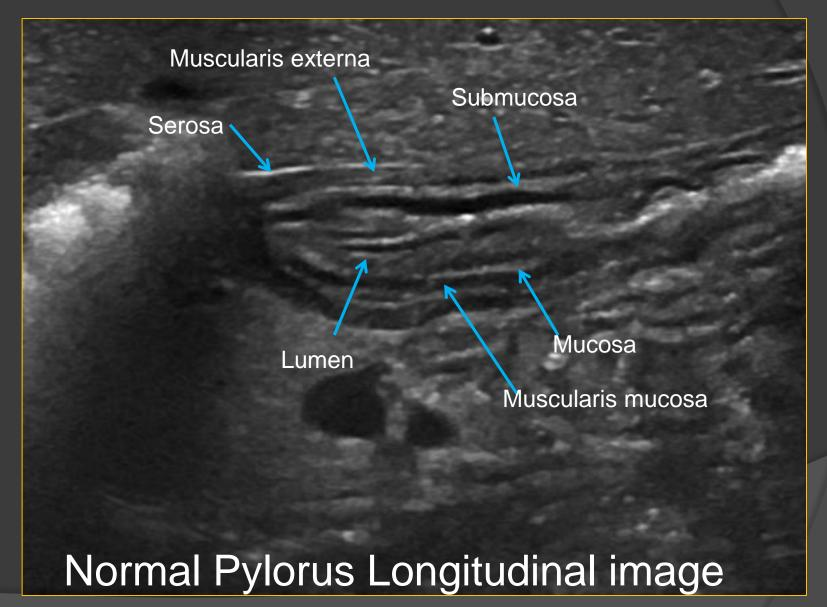

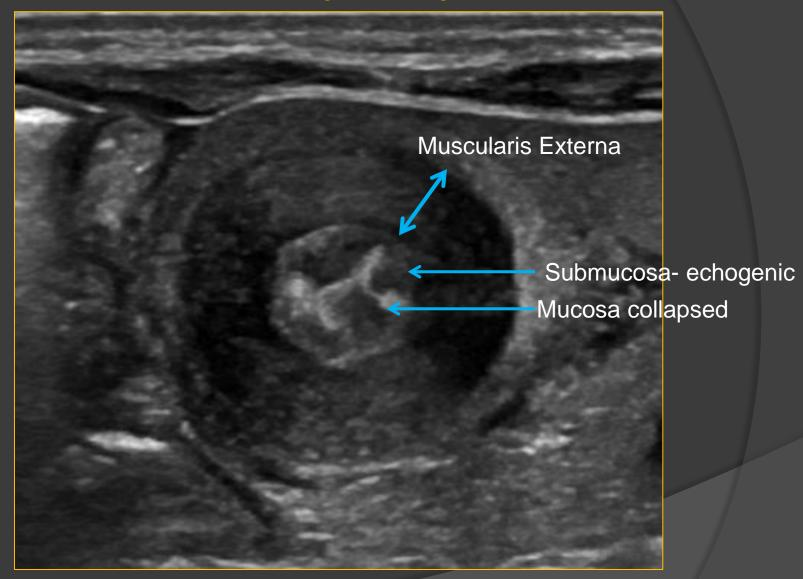

Abnormal Pylorus Transverse image

Serosa

Submucosa

Muscularis externa

Lumen

Stomach

Duodenum

Abnormal Pylorus Longitudinal image

Sonographic Technique for Pylorus US

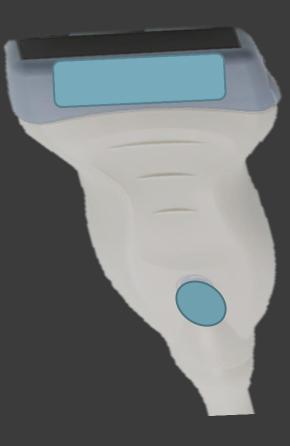

High frequency linear transducer must be used for optimal evaluation of pyloric anatomy.

- Supine position, or

- Right posterior oblique

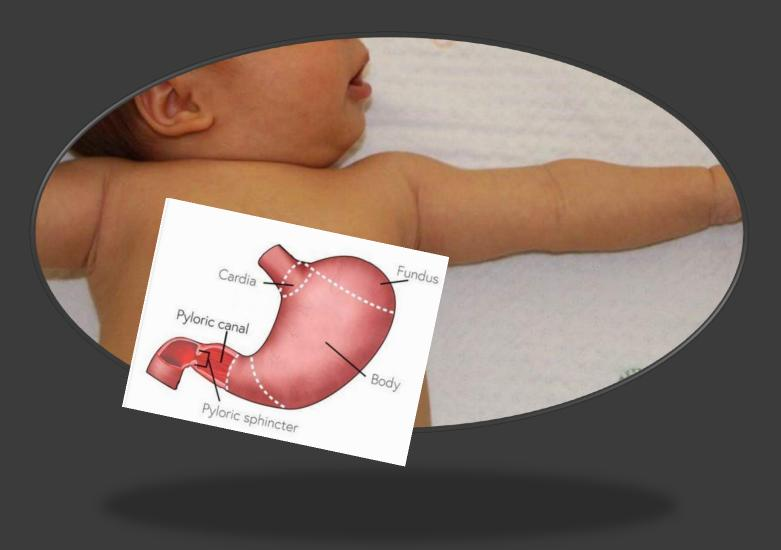

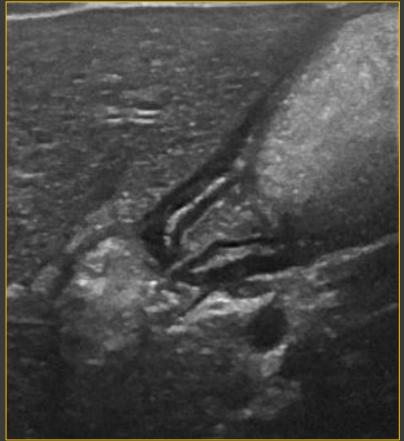

Normal pyloric muscle: - Measures <3mm thick

Normal pyloric channel: - 11 to 14 mm in length

Diagnostic Criteria: Normal

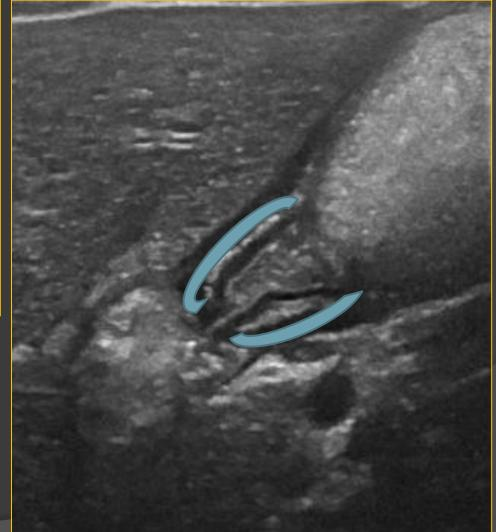

Normal Pylorus US

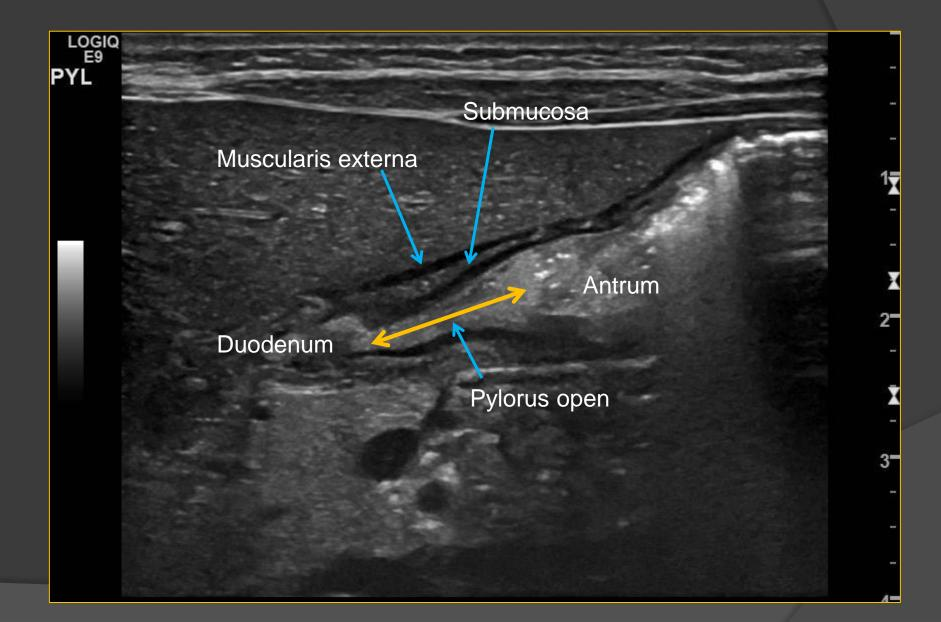

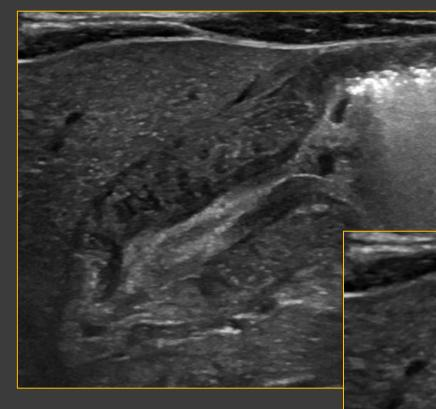

Diagnostic Criteria: Abnormal

Pyloric muscle thickness >3mm

Pyloric canal length >15mm

How to measure pylorus muscle: Long axis

Incorrect, overmeasured

Correctly measured

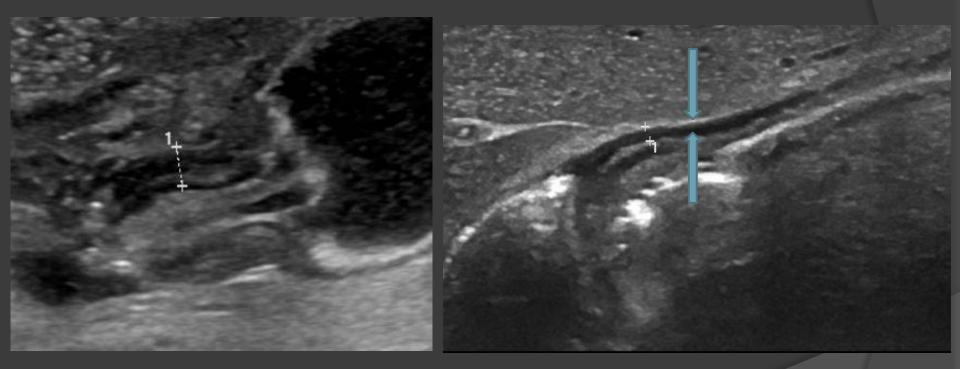





How to measure pylorus muscle: Short axis

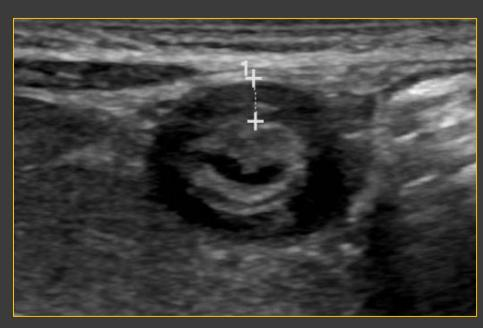



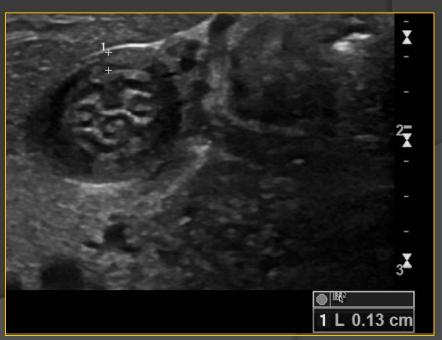



Sonographic Signs of Pyloric Stenosis:

Target sign – Peripheral ring of hypertrophied hypoechoic muscle surrounding central echogenic mucosa, resembling a doughnut.

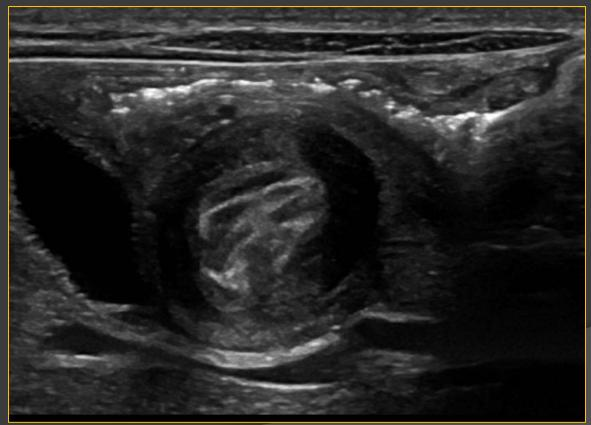

Sonographic Signs of Pyloric Stenosis:

Antral nipple sign – redundant pyloric mucosa protruding into the gastric antrum (orange arrow)

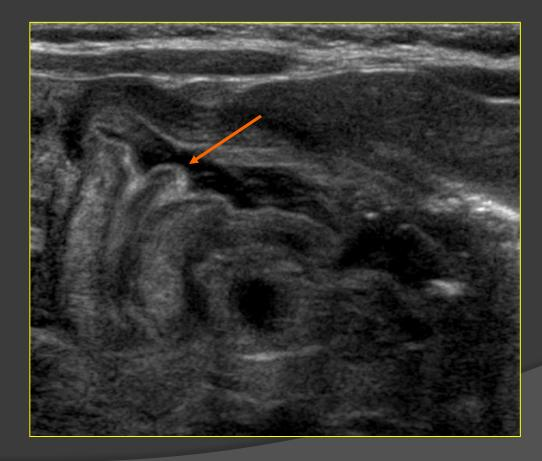

Sonographic Signs of Pyloric Stenosis:

Cervix sign - Extension of hypertrophied pyloric muscle into the antrum and elongated pyloric channel form an image that resembles a cervix

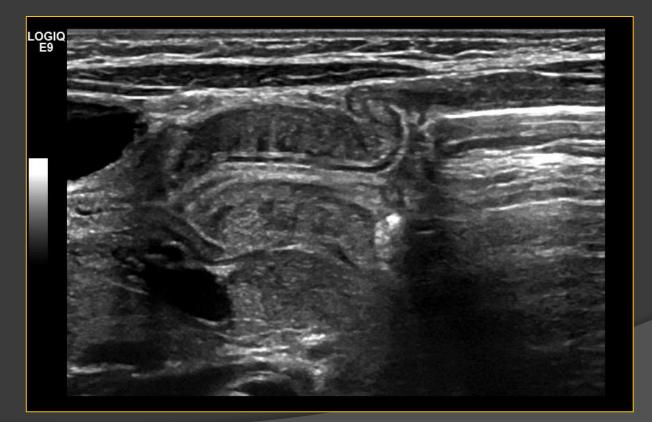

Pitfalls in Diagnosis

Over measuring pyloric muscle thickness-

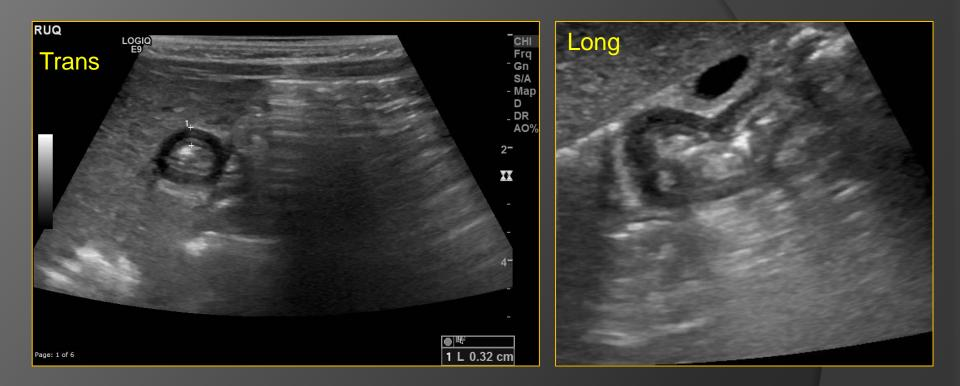

First Ultrasound: Pyloric muscle thickness read as 3 mm, and hence equivocal for pyloric stenosis.

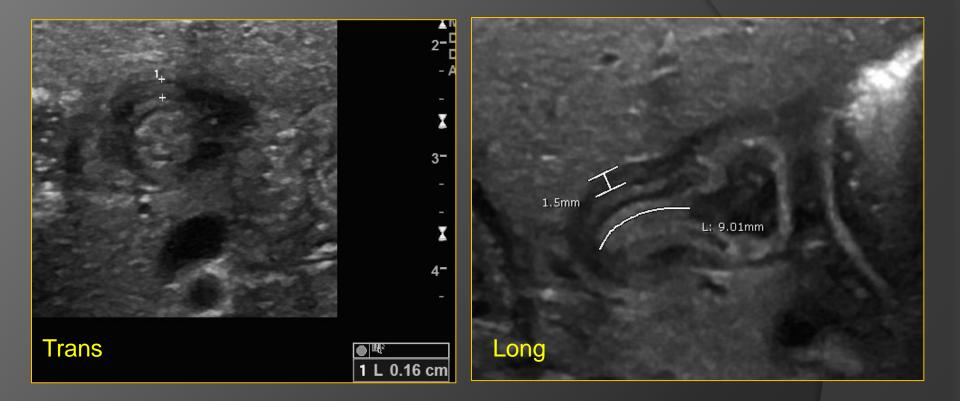

Repeat Ultrasound (next day): Pyloric muscle thickness read as 1.5 mm and normal.

Correct measurement obtained using higher frequency(15MHz) transducer with MSK setting, and excluding the submucosa.



Correctly measured

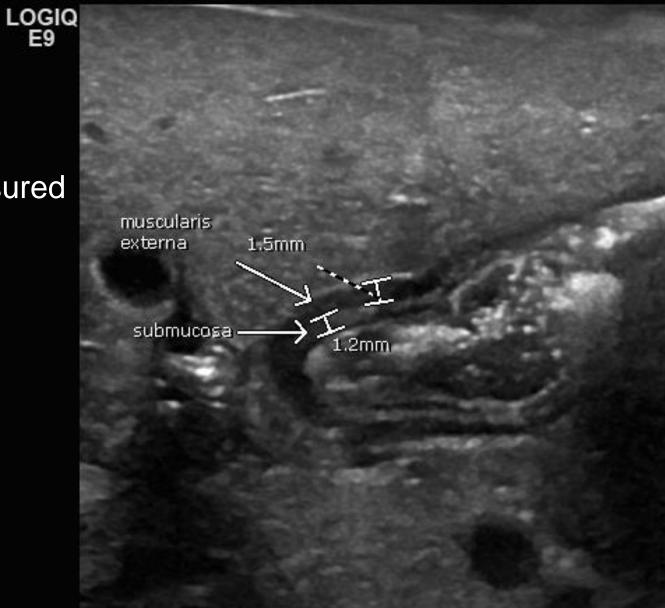

Stomach gas can obscure the pylorus

Patient should be turned to right posterior oblique position to displace stomach gas, and to better visualize the pylorus as fluid distends the gastric antrum.

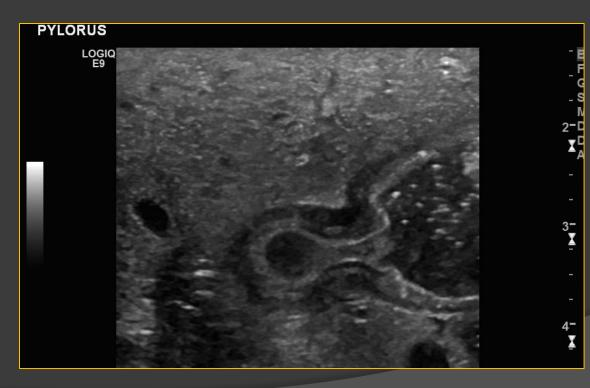

Posterior displacement of pylorus

It is important to know that when the stomach is over distended, the pylorus can flip posteriorly and may be hard to find

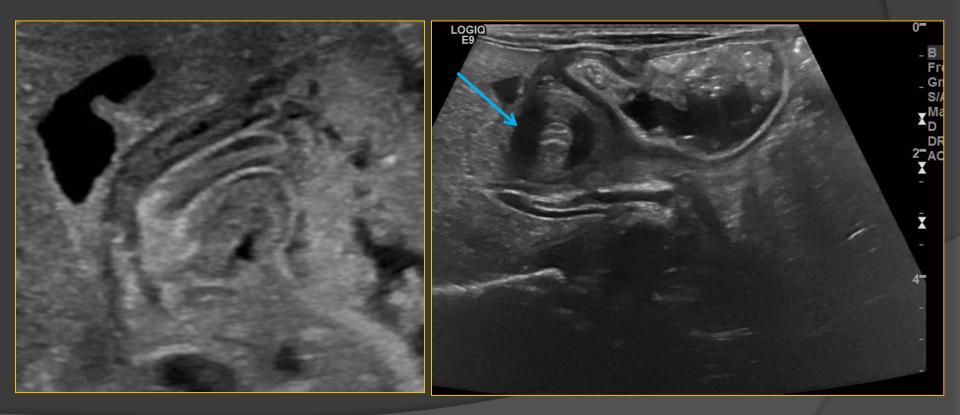

Beware of the GE junction!

The gastro esophageal junction can be mistaken for pylorus, so remember to look carefully, by ensuring you see the stomach antrum proximally and duodenal bulb distally.

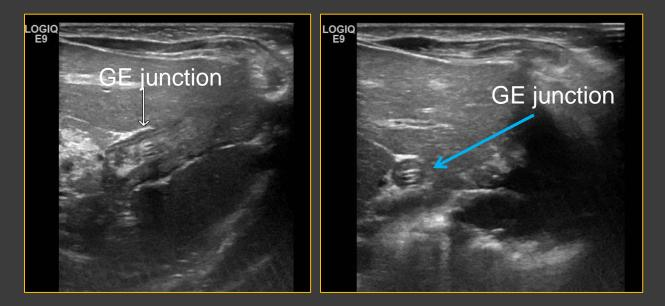

In this infant, the enteric tube was seen passing through the gastro esophageal junction which was thus distinguished from the pylorus.

Look for hydronehrosis as a potential cause of emesis

When the pylorus is normal, remember to scan the kidneys to evaluate for hydronephrosis or ureteropelvic junction obstruction, where the renal pelvis causes mass effect on the pylorus.

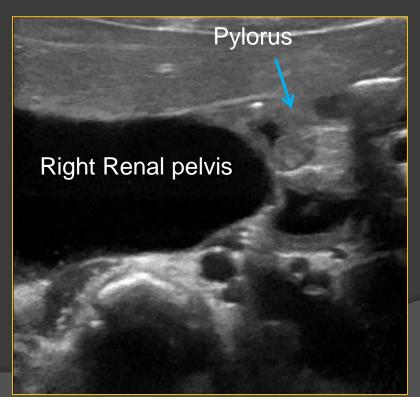

If pylorus is normal, evaluate the midline vessels

When the pylorus is normal, and there is strong history of emesis, remember to evaluate the midline mesenteric vessels carefully to look for whirlpool sign.

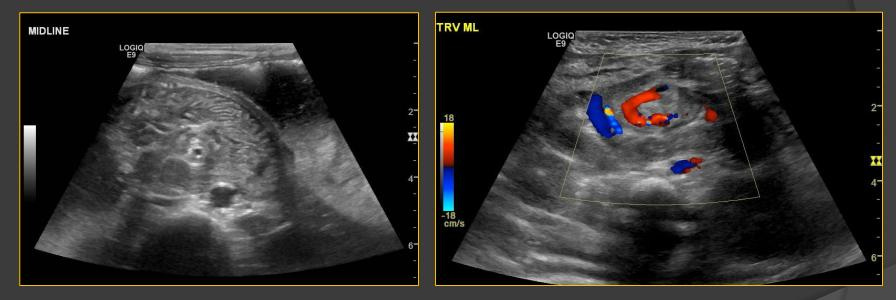

In this infant, there was abnormal swirling of midline mesenteric vessels concerning for malrotation & volvulus!

Take Home Points:

- Recognize muscularis externa as the outermost hypoechoic layer that should be measured for pyloric muscle thickness.
- 2. Differentiate this from submucosa which is the thick echogenic layer deep to muscularis externa. Submucosa should be excluded while measuring muscle thickness.
- 3. Most textbooks recommend measuring the pylorus in transverse section, but in our experience, measurements are easier and more accurate in longitudinal sections, so try both.



Author info: tcielma@childrensnational.org anjumnb@gmail.com